PUVVADA ARUNA

30/11/2021 18:44:48

75 Years

Female

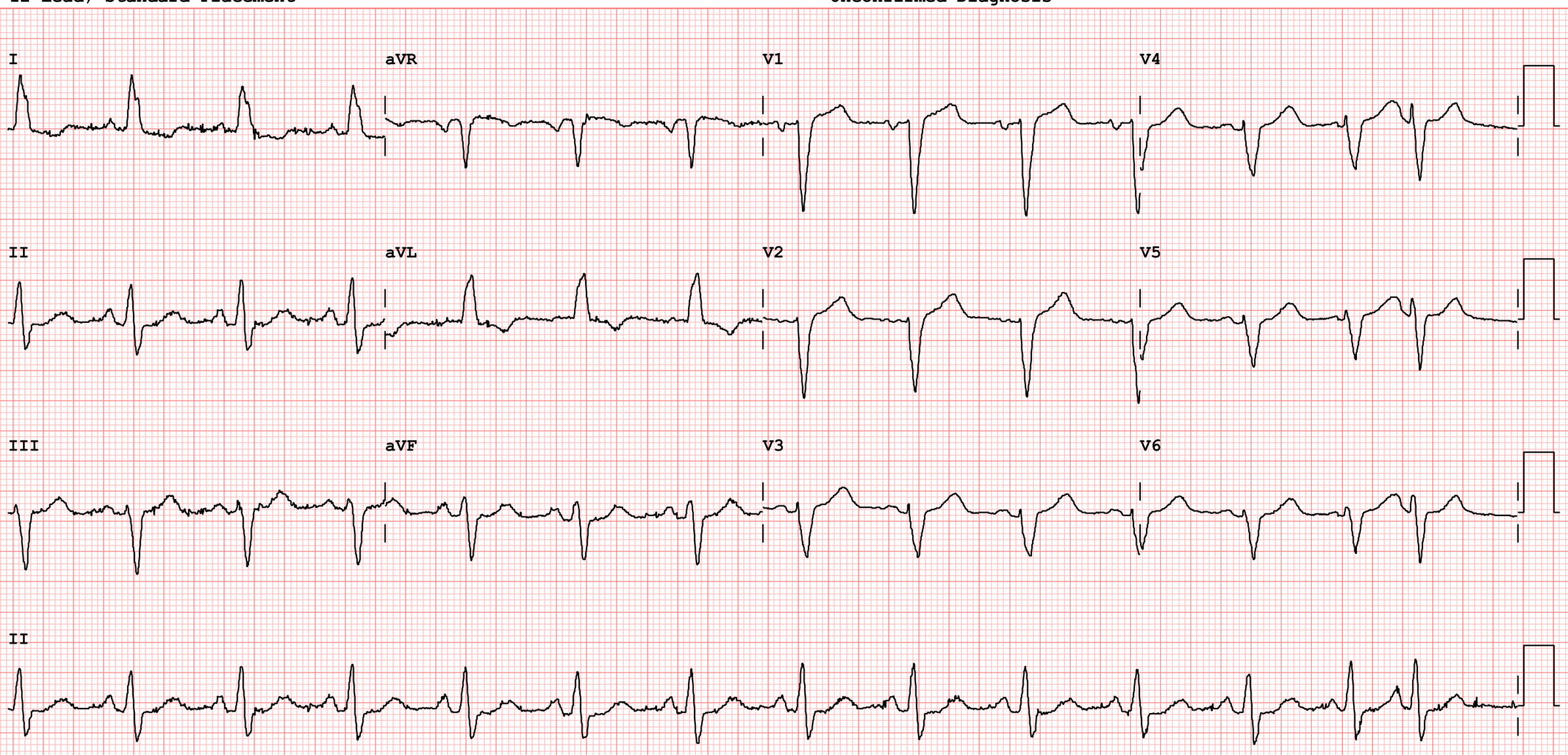
SRINIVASA HEART CENTRE,HNK,WGL.

Rate	82	. SINUS RHYTHM	normal P axis, V-rate 50- 99
RR	732	. ATRIAL PREMATURE COMPLEX	SV complex w/ short R-R interval
PR	166	. PROBABLE LEFT ATRIAL ENLARGEMENT	P >50mS, <-0.10mV V1
QRSD	136	. LEFT BUNDLE BRANCH BLOCK	QRSd>120, broad/notched R
QT	413		
QTcB	483		
QTcF	458		
--AXIS--			
P	61		
QRS	-19		
T	108		

- ABNORMAL ECG -

12 Lead; Standard Placement

Unconfirmed Diagnosis



Device:

Speed: 25 mm/sec

Limb: 10 mm/mV

Chest: 10.0 mm/mV

F 60~ 0.15-150 Hz

100B CL

P?